

Available online through

www.jbsoweb.com

ISSN 2321 - 6328

Research Article

PRELIMINARY ACUTE ORAL TOXICITY STUDY OF THE WATER EXTRACT OF PHYSALIS MINIMA LEAVES

Noor Zafirah Ismail, Hasni Arsad *, Nur Afiqah Lokman, Nurul Izzati Jaafar, Nor Hasyimah Haron Advanced Medical and Dental Institute, Universiti Sains Malaysia, Bertam, 13200 Kepala Batas, Penang, Malaysia *Corresponding Author Email: hasniarsad@usm.my

Article Received on: 05/10/18 Accepted on: 13/11/18

DOI: 10.7897/2321-6328.06595

ABSTRACT

Physalis minima has been used in traditional medicine for the treatment of different ailments. Thus, it is necessary to evaluate the toxicity of this plant's extract to prevent any unwanted side effects. This study aimed to determine the acute oral toxicity level of water extract of *P. minima* leaves on female Sprague Dawley rats at a dosage of 2000 mg/kg for a period of 14 days using the Organisation for Economic Co-Operation and Development (OECD) Guideline 423. The findings showed no mortality and no change in behavioural pattern. Besides, the body weight of rats increased throughout the study. The rats' internal organs showed a normal histopathological architecture compared to the control group. Hence, it can be concluded that the oral administration of water extract of *P. minima* did not produce any significant toxic effects on rats.

Keywords: Acute oral toxicity; Water extract; Female Sprague Dawley Rats; Histopathology; Physalis minima

INTRODUCTION

Nowadays, herbal medicines are widely accepted as an alternative medicine in healthcare due to its natural origin. Therefore, through toxicity studies, the toxicology of plant extracts can be determined to safeguard people's health and raise public awareness on toxicity. Toxicology study is significant in the preclinical safety evaluation of medicines before it can be implemented and assessed in humans. It also helps to determine whether a new drug should be adopted for clinical use or not¹. According to Chinedu et al, acute toxicity is defined as the unwanted effect that occurs either immediately or at a short time interval after a single or multiple administration of a substance within 24 hours². Usually, the effects will be observed on day 7 or 14 after dosing, but occasionally it can be detected as early as 24 hours³.

Plants contribute many essential nutrients, vitamins and chemical compounds. Therefore, plants play an important role in the development of new drugs for the treatment and prevention of diseases⁴⁻⁷. *Physalis minima* is a member of the Solanaceae family and is known as letup-letup in Malaysia. Besides Malaysia, it is also widely found in Singapore, Australia, India, Baluchistan, Afghanistan and Tropical Africa⁸. This plant has been used in various local remedies as a diuretic and antipyretic compound⁹ and to treat ailments like headache, fever, hypertension, diabetes and lower abdominal pain¹⁰. Moreover, it has also shown anti-cancer activities¹¹.

To date, no study has been done to investigate the toxicity of *P. minima* leaves water extract. Many people believe that since herbal medicine originates from nature it does not possess any side effects or toxic effects. Therefore, toxicity analysis should be carried out to document herbal plants to ensure that consumers can benefit from herbal medicine without neglecting possible toxic effects. The toxicology evaluation of *P. minima* leaves water extract is very important to recognise the side effects, especially for people who consume it as a supplement or

medicine. This study is in line with Stanković et al. (2016) who reported that traditional medicine in the form of water extract is used more often compared to alcoholic extract in oral applications¹². Hence, the purpose of this study is to investigate the possible acute toxic effects of *P. minima* water extract in female rats according to the Organization for Economic Co-Operation and Development Guideline (OECD) Guideline 423¹³.

MATERIALS AND METHODS

Plant material

P. minima leaves were obtained from Kepala Batas, Penang, Malaysia. Voucher specimens of this plant were deposited in the Herbarium Unit, School of Biological Sciences, Universiti Sains Malaysia (voucher number 11723).

Preparation of extract

The leaves were first washed with tap water to remove dirt and then thoroughly rinsed with distilled water. Next, the leaves were cut into small pieces and soaked in distilled water at a 1:10 ratio for 24 hours. The obtained extract was agitated using a shaker at room temperature. After that, it was filtered and transferred to a round bottom flask, labelled and immediately subjected to freezedrying for four days. Finally, the extract was stored at -20°C until further use.

Experimental design for acute oral toxicity

Animal

The study was performed after getting approval from Animal Ethics Committee, Universiti Sains Malaysia (AECUSM). Ref. No: USM/Animal Ethics Approval/2014/593. Six healthy young nulliparous and non-pregnant female rats (*Rattus norvegicus*) of the Sprague Dawley strain were obtained from the animal house facility of Animal Research Centre of Advanced Medical and

Dental Institute, Universiti Sains Malaysia, Penang, Malaysia. Female rats were selected for this study because we would like to further our study by using *P. minima* extract to inhibit the proliferation of breast cancer cells in female rats. To sustain and control the test facility's environment, the rats were housed one per cage under controlled temperature $(24\pm1^{\circ}C)$, relative humidity (30% to 40%) and lighting (12/12-hour light-dark cycle) with free access to water and food. The OECD Guideline 423 for laboratory animals were followed. Experimental cages were tagged with a label corresponding to the rat in it, while permanent ink of different colours was used to identify individual rats by marking their tails. The rats were acclimatised in the experimental room for five days and their feeding and drinking were checked before commencing the study.

Dose administration

P. minima water extract (2000 mg/kg) was administered using the oral gavage technique. According to OECD (2001), a limit dose of 2000 mg/kg is essential for the member countries for imposition. However, there are ranges of 2000 to 5000 mg/kg for substance in few countries which have a requirement for information on toxicity at dose levels²⁵. This research followed Tammu et al. (2013) for the limit test of 2000 mg/kg since the methanolic extract of *P. minima* leaves was found to be non-toxic as it did not cause any toxic symptoms and mortality up to the dose of 2000 mg/kg¹⁵.

Acute oral toxicity test

The rats were subjected to a fasting period of 12 hours prior to the oral administration of a single dose of *P. minima* water extract. Three rats were administered with a single dose of 2000 mg/kg via oral gavage. The rats were continuously monitored for 12 hours after dosing for any abnormalities in general behaviour and signs of toxicity or death. After dosing, each rat was observed for clinical signs of abnormal behavioural. The body weight, food consumption, fluid intake and behavioural pattern of rats were recorded each day until day 14.

Histopathology

At day 15, the rats were humanely euthanized by using carbon dioxide²⁴. Vital organs such as kidney, liver, brain and lung were carefully excised and any adherent tissues were trimmed off. The excised organs were fixed in 1.23 mol/L of 10% neutral buffered formalin (pH 7.4). The tissues were processed by first clearing it in xylene, followed with graded alcohol and then embedded in paraffin, sectioned into 3 µm slices and stained with haematoxylin and eosin. Slides were cover-slipped with a thin glass and an appropriate adhesive mounting medium (DPX) was used for overall morphological evaluation. Staining preparation was performed whereby slides were deparaffinized in xylene and rehydrated through a serial dilution of alcohol (95%, 80%, 70% and 50%) and water. Slides were then immersed in Harris haematoxylin for 20 min before rinsing with water. After rinsing, the slides were differentiated in 0.5% acid alcohol for 2 to 3 dips before rinsing with water for 2 min. Next, slides were placed in 0.3% ammonia until the tissue section turned bright blue in colour. Then, the slides were thoroughly washed and dipped in 95% alcohol. Finally, the slides were counterstained with eosin and then dehydrated in 95% alcohol for 30 dips, followed by dehydrating it through a serial solution of absolute alcohol, clearing with xylene and drying and mounting in DPX.

RESULTS

Body weight, food consumption, fluid intake and behavioural pattern of rats

The body weight of rats in both control and treated groups progressively increased throughout the study period, as shown in Table 1. Besides that, all rats appeared consistently healthy throughout the 14 days of experiment. During treatment, the rats continued with their regular food and fluid intake, which caused weight gain over the course of the study. No death was recorded and no other significant observation deviant from the norm was seen in the rats. On the other hand, during behavioural observation of the rats after dosing, an elevated respiration rate for the first 30 min was noted in the extract treated group. In addition, an increase in somatomotor activity was observed for the first 30 mins and at 4 h in this treated group. This could have occurred due to the stress of receiving the oral administration of the extract. The behavioural observations are summarised in Table 2.

Histopathology analysis

Rats were subjected to a detailed post-mortem examination of internal organs, which did not reveal any macroscopic differences in size, colour or texture. A single dose administration of the 2000 mg/kg of P. minima extract did not affect the brain, kidney, liver and lungs as it did not cause lethality throughout the 14 days of treatment. Fig. 1 illustrates the histopathological examination of the treated rats' brain, kidney, liver and lungs stained with haematoxylin and eosin stain, which showed no remarkable lesions that could be attributed as the effect of a single dose of *P*. minima leaves water extract. Fig. 1(a) and (b) show normal Purkinje cells without any degeneration. Besides, both grey and white matter were revealed to be normal under microscopic examination. Likewise, no empty cytoplasm, no damage to neurons and no nuclear shrinkage were observed. Fig. 1(c) represents the kidney section, which shows normal cells lining the Bowman's capsule. Next, in Fig. 1(d), the liver section containing the portal tract, portal vein, portal artery, bile duct, sinusoids and hepatocytes are shown. No abnormal morphologies were seen in all these cells compared to the control group. Fig. 1(e) shows the lung section, whereby alveolar spaces, alveolar wall and intact bronchiolar epithelial cells with normal morphology were observed. Clara cells or non-ciliated bronchiolar cells located in the bronchiolar epithelium presented no undifferentiated epithelial cells.

DISCUSSION

Acute oral toxicity test performed on rats can be used to evaluate natural remedies' various pharmacological activities. This test is widely used to identify and classify the substances that can cause acute damage to living organisms in high doses¹⁴. Thus, it is very important to ensure that a definitive assessment of the safety of medicinal plants is conducted when the medicinal plants have enough potential for development into pharmacological products¹⁴.

There is no published report on the toxicity of *P. minima* water extract despite the extensive use of this plant in various herbal remedies. However, Tammu et al. (2013) have performed an antiulcer activity analysis of *P. minima* using methanol extract¹⁵. In this research, no rats exhibited any signs of clinical toxicity due to a single oral dose of 2000 mg/kg of *P. minima* water extract and the treatment did not alter their feeding or fluid intake. This indicates that *P. minima* extract can be categorised as a non-toxic material with no clinical toxicity when orally administered for a short time¹⁶. In clinical settings, a weight loss of more than 10% of the initial body weight is considered scientifically significant^{17,} ¹⁸. Rats treated with *P. minima* water extract continued to gain weight throughout the 14 days of experiment. According to Angelina et al. (2012), the alteration of body weight gain and organ weights of the treatment groups compared to the control group will reflect the toxicity of the substance¹⁹. In this study, there were no significance differences in body weight gain with control group in the result analysis in $p \ge 0.05$. This concurs with the acute oral toxicity evaluation study by Saleem et al. (2017) and Ardiana et al. (2017), who reported that animals administered with Saccharum munja and Camellia sinensis extract respectively, had normal body weight gain and food and fluid intake for 14 days^{20, 21}. In this study, no lesions or changes in colour for both the control and treated groups were found during macroscopic observation of organs.

Moreover, no abnormalities were discovered in the tissues during the histological examination of treated rats compared to the control rats. This finding agrees with the report by Bigliani et al. (2010) who observed no abnormalities during histological examination of rats treated with water extract from *Larrea divaricate*²². Apart from that, Kamonwannasit et al. (2013) reported no signs of toxicity in water extract of *Aquilaria crassna* at the dose of 2000 mg/kg²³. Since the present study is the first experiment conducted to examine the acute oral toxicity of *P. minima* water extract in rats, the findings are crucial. Nevertheless, it is too early to confirm the safety of *P. minima* because it has been only tested in an experimental animal. However, this investigation has contributed some information on toxicity that can be applied in future research.

Table 1: Effects of the extract on body weight, food consumption and fluid intake of rats in acute toxicity study

Groups	Control	2000 mg/kg PMWE							
Body weight (g)									
1 st Day	256.67±15.27	229.00±10.47							
7 th Day	257.72±6.70	230.85±4.43							
14 th day	260.55±11.56	233.20±7.03							
	Food consumption (g)								
1 st Day	16.90±4.11	15.38±3.72							
7 th Day	17.62±1.15	16.10±1.59							
14 th day	17.66±2.64	16.71±2.33							
	Fluid intake (mL)								
1 st Day	25.74±5.58	25.81±5.41							
7 th Day	21.85±2.08	27.10±3.46							
14 th day	26.62±2.86	27.15±1.79							

Note: PMWE: P. minima water extract; Values are presented as mean ± SEM; N=3.

Table 2. Behavioural patterns of rats in extract treated at dose 2000	mg/kg and control groups
---	--------------------------

Parameters	Observations of control and <i>P. minima</i> leaves extracts treated groups											
	30	mins	4h		24h		48 h		7 days		14 days	
	CG	TG	CG	TG	CG	TG	CG	TG	CG	TG	CG	TG
Fur and skin	Ν	Ν	Ν	Ν	Ν	Ν	Ν	Ν	Ν	Ν	Ν	Ν
Eyes and Nose	Ν	Ν	Ν	Ν	Ν	Ν	Ν	Ν	Ν	Ν	Ν	Ν
Salivation	Ν	Ν	Ν	Ν	Ν	Ν	Ν	Ν	Ν	Ν	Ν	Ν
Respiration	Ν	Ι	Ν	Ν	Ν	Ν	Ν	Ν	Ν	Ν	Ν	Ν
Urination	Ν	Ν	Ν	Ν	Ν	Ν	Ν	Ν	Ν	Ν	Ν	Ν
Faeces consistency	Ν	Ν	Ν	Ν	Ν	Ν	Ν	Ν	Ν	Ν	Ν	Ν
Somatomotor activity and behaviour pattern	N	Ι	N	Ι	Ν	N	N	Ν	N	N	Ν	N
Sleep	Ν	Ν	Ν	Ν	Ν	Ν	Ν	Ν	Ν	Ν	Ν	Ν
Mucous membrane	Ν	Ν	Ν	Ν	Ν	Ν	Ν	Ν	Ν	Ν	Ν	Ν
Convulsions and tremors	NF	NF	NF	NF	NF	NF	NF	NF	NF	NF	NF	NF
Coma	NF	NF	NF	NF	NF	NF	NF	NF	NF	NF	NF	NF
Mortality	NF	NF	NF	NF	NF	NF	NF	NF	NF	NF	NF	NF

Note: CG: Control groups; TG: P. minima extract groups; N: Normal, P: Present, I: Increased, NF: Not found

Noor Zafirah Ismail et al. Journal of Biological & Scientific Opinion • Volume 6 (5). 2018

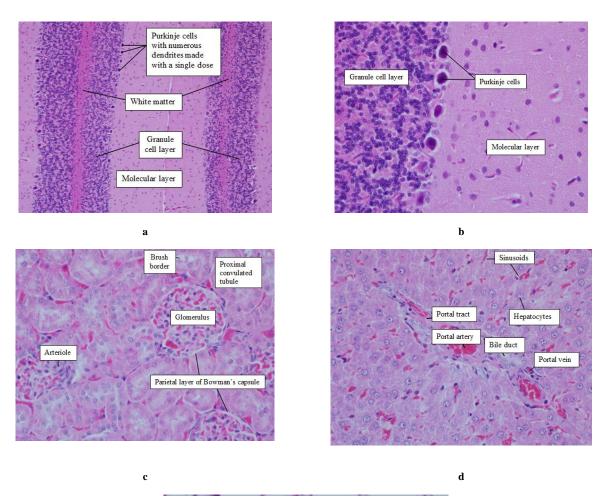

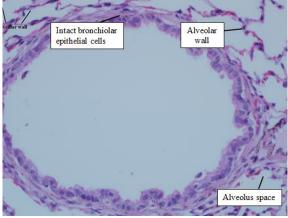

Fig. 1: Photomicrograph image of the (a) and (b) brain, (c) kidney, (d) liver and (e) lung of water extract of *P. minima* treated groups at dose 2000 mg/kg stained with haematoxylin and eosin. (a) Scale bar 100 µm (x10) while (b) to (e) scale bar 20 µm (x40)

e

CONCLUSION

This study showed that *P. minima* water extract is non-toxic via the oral acute toxicity test performed on rats. Nonetheless, further studies should be conducted to perform biochemical and haematological analyses of rats treated with water extract of *P. minima*.

ACKNOWLEDGEMENT

We thank the Bridging Grant (304/CIPPT/6316024) and Research University Grants (1001/CIPPT/811232) for financial support and various local authorities for granting us permission to collect the plant samples.

REFERENCES

1. de Lima-Saraiva SRG, Guimarães AL, de Oliveira AP, Saraiva HCC, de Oliveira-Júnior RG, de Barros VRP, et al. Antioxidant activity and acute toxicity of *Neoglaziovia variegata* (Bromeliaceae). African Journal of Biotechnology. 2012; 11(75): p. 13998-4006.

2. Chinedu E, Arome D, Ameh FS. A new method for determining acute toxicity in animal models. Toxicology International. 2013; 20(3): p. 224-226.

3. Gad SC. Rodents model for toxicity testing and biomarkers. In: Gupta RC, editor. Biomarkers in Toxicology. 2nd ed. Boston: Academic Press; 2014. p. 7-69.

4. Ismail NZ, Arsad H, Samian MR, Hamdan MR. Determination of phenolic and flavonoid contents, antioxidant activities and GC-MS analysis of *Clinacanthus nutans* (Acanthaceae) in different locations. AGRIVITA Journal of Agricultural Science. 2017; 39(3): p. 335-344.

5. Ismail NZ, Arsad H, Samian MR, Hamdan MR, Othman AS. Assessment of three plastid DNA barcode markers for identification of *Clinacanthus nutans* (Acanthaceae). 3 Biotech. 2018; 8(62): p. 1-8.

6. Jothy SL, Zakaria Z, Chen Y, Lau YL, Latha LY, Sasidharan S. Acute oral toxicity of methanolic seed extract of *Cassia fistula* in mice. Molecules. 2011; 16(6): p. 5268-5282.

7. Zaleha MT, Hani Nadirah Z, Wan Nuraini WA, Hasni A. Antiproliferative effect of the methanol extract of *Goniothalamus umbrosus* leaves on Hela cells. Journal of Biological and Scientific Opinion. 2018; 6(2): p. 17-22.

8. Chothani DL, Vaghasiya HU. A phyto-pharmacological overview on *Physalis minima* Linn. Indian Journal of Natural Products and Resources. December 2012; 3(4): p. 477-482.

9. Kallianpur SS, Gokarn RA, Rajashekhar N. Identity of Taṅkārī (*Physalis minima* Linn.) in Ayurvedic classics: A literature review. Ancient Science of Life. 2016; 36(1): p. 6-11.Lim TK. Edible medicinal and non-medicinal plants. Dordrecht: Springer; 2012

11. Leong OK, Muhammad TST, Sulaiman SF. Cytotoxic activities of *Physalis minima* L. chloroform extract on human lung adenocarcinoma NCI-H23 cell lines by induction of apoptosis. Evidence-Based Complementary and Alternative Medicine. 2009; 2011: p. 1-10.

Stanković N, Mihajilov-Krstev T, Zlatković B, Stankov-Jovanović V, Mitić V, Jović J, et al. Antibacterial and antioxidant activity of traditional medicinal plants from the Balkan Peninsula. NJAS-Wageningen Journal of Life Sciences. 2016; 78: p. 21-28.
Organisation for Economic Co-operation and Development. Test No. 423: Acute oral toxicity-Acute toxic class method. OECD Publishing; 2002.

14. Nascimento DK, Souza IA, Oliveira AFD, Barbosa MO, Santana MA, Pereira Junior DF, et al. Phytochemical screening

and acute toxicity of aqueous extract of leaves of *Conocarpus erectus* Linnaeus in Swiss Albino Mice. Anais da Academia Brasileira de Ciências. 2016; 88(3): p. 1431-1437.

15. Tammu J, Ramana KV, Thalla S. Antiulcer activity of methanolic extract of *Physalis minima* leaves. International Journal of PharmTech Research. 2013; 5(2): p. 337-340.

16. Parasuraman S. Toxicological screening. Journal of Pharmacology and Pharmacotherapeutics. 2011; 2(2): p. 74-79.

17. Teo S, Stirling D, Thomas S, Hoberman A, Kiorpes A, Khetani V. A 90-day oral gavage toxicity study of dmethylphenidate and d, 1-methylphenidate in Sprague–Dawley rats. Toxicology. 2002; 179(3): p. 183-196.

18. Vaghasiya Y, Shukla V, Chanda S. Acute oral toxicity study of *Pluchea arguta* boiss extract in mice. Journal of Pharmacology and Toxicology. 2011; 6(2): p. 113-123.

19. Angelina M, Dewijanti ID, Banjarnahor S, Yuliani T. Acute Toxicity Studies of *Brucea javanica* merril leaves extract on mice. Journal of Tropical Life Science. 2012; 2(2): p. 29-31.

20. Ardiana L, Ekayanti M, Najib SZ, Sauriasari R, Elya B. Preliminary acute oral toxicity study of white tea leaf (*Camellia sinensis* (L.) Kuntze) ethanolic extracts. Pharmacognosy Journal. 2017; 9(4): p. 479-482.

21. Saleem U, Amin S, Ahmad B, Azeem H, Anwar F, Mary S. Acute oral toxicity evaluation of aqueous ethanolic extract of *Saccharum munja* Roxb. roots in albino mice as per OECD 425 TG. Toxicology reports. 2017; 4: p. 580-585.

22. Bigliani M, Grondona E, Zunino P, Ponce A. Effects of *Cecropia pachystachya* and *Larrea divaricata* aqueous extracts in mice. Human and Experimental Toxicology. 2010; 29(7): p. 601-606.

23. Kamonwannasit S, Nantapong N, Kumkrai P, Luecha P, Kupittayanant S, Chudapongse N. Antibacterial activity of *Aquilaria crassna* leaf extract against *Staphylococcus epidermidis* by disruption of cell wall. Annals of Clinical Microbiology and Antimicrobials. 2013; 12(1): p. 1-7.

24. Boivin GP, Hickman DL, Creamer-Hente MA, Pritchett-Corning KR, Bratcher NA. Review of CO_2 as a euthanasia agent for laboratory rats and mice. Journal of the American Association for Laboratory Animal Science. 2017; 56(5): p. 491-499.

25. Organisation for Economic Co-operation and Development. No. 24: Guidance document on acute oral toxicity testing. OECD Publishing; 2001.

Cite this article as:

Noor Zafirah Ismail *et al.* Preliminary acute oral toxicity study of the water extract of *Physalis minima* leaves. J Biol Sci Opin 2018;6(5):111-115.

http://dx.doi.org/10.7897/2321-6328.06595

Source of support: Bridging Grant (304/CIPPT/6316024) and Research University Grants (1001/CIPPT/811232) Conflict of interest: None Declared

Disclaimer: JBSO is solely owned by Moksha Publishing House - A non-profit publishing house, dedicated to publish quality research, while every effort has been taken to verify the accuracy of the contents published in our Journal. JBSO cannot accept any responsibility or liability for the site content and articles published. The views expressed in articles by our contributing authors are not necessarily those of JBSO editor or editorial board members.